

CASE REPORT

Open Access



Hepatitis B virus reactivation in seronegative occult hepatitis B patient receiving ibrutinib therapy

Lok-Ka Lam¹, Thomas Sau Yan Chan¹, Yu-Yan Hwang¹, Lung-Yi Mak^{1,2}, Wai-Kay Seto^{1,2}, Yok-Lam Kwong¹ and Man-Fung Yuen^{1,2,3*}

Abstract

Background Ibrutinib is a Bruton's tyrosine kinase (BTK) inhibitor approved for the treatment for several mature B-cell malignancies. Reactivation of hepatitis B virus (HBV) is a well-described complication in patients with chronic HBV infection or prior HBV exposure undergoing cytotoxic or immunosuppressive chemotherapy for hematologic malignancies. This phenomenon has been frequently reported with rituximab. However, published data on the risk of HBV reactivation induced by ibrutinib are scarce. Cases of HBV reactivation in hematologic patients receiving ibrutinib therapy have recently been described, but limited only to overt hepatitis B patients or seropositive occult hepatitis B patients.

Case presentation We report the first case of HBV reactivation during ibrutinib treatment in an asymptomatic 82-year-old woman with seronegative occult hepatitis B patient (i.e., negative for HBsAg, anti-HBc and anti-HBs). Four months after ibrutinib treatment, her liver function test (LFT) was deranged, with seroconversion to HBsAg positivity. Serum hepatitis B virus DNA was quantified to be 1.92×10^8 IU/ml. Antiviral treatment was initiated, and viral load was gradually suppressed with improvement in LFT.

Conclusions Our case illustrated that in populations with a high incidence of HBV exposure, systematic screening for HBV exposure is essential prior to ibrutinib treatment, followed by serial monitoring of serologic and molecular markers of hepatitis B. There is a need for an international consensus to support the recommendation of antiviral prophylaxis against HBV reactivation in patients using ibrutinib.

Keywords HBV reactivation, Ibrutinib, B cell depletion, Occult hepatitis B, Case report

*Correspondence:

Man-Fung Yuen

mfyuen@hkucc.hku.hk

¹Department of Medicine, School of Clinical Medicine, The University of Hong Kong, Pokfulam, Hongkong

²State Key Laboratory of Liver Research, The University of Hong Kong, Pokfulam, Hongkong

³Queen Mary Hospital, Professorial Block, 102, Pokfulam Road, Hong Kong



© The Author(s) 2023. **Open Access** This article is licensed under a Creative Commons Attribution 4.0 International License, which permits use, sharing, adaptation, distribution and reproduction in any medium or format, as long as you give appropriate credit to the original author(s) and the source, provide a link to the Creative Commons licence, and indicate if changes were made. The images or other third party material in this article are included in the article's Creative Commons licence, unless indicated otherwise in a credit line to the material. If material is not included in the article's Creative Commons licence and your intended use is not permitted by statutory regulation or exceeds the permitted use, you will need to obtain permission directly from the copyright holder. To view a copy of this licence, visit <http://creativecommons.org/licenses/by/4.0/>. The Creative Commons Public Domain Dedication waiver (<http://creativecommons.org/publicdomain/zero/1.0/>) applies to the data made available in this article, unless otherwise stated in a credit line to the data.

Background

Reactivation of hepatitis B virus (HBV) is a well-described complication in patients with chronic HBV infection receiving immunosuppressants. Currently, patients with chronic HBV infection (positive for hepatitis B surface antigen, HBsAg+) or past exposure to HBV (positive for antibody to hepatitis B core antigen, anti-HBc+) should be risk-stratified based on the type of immunosuppression. The risk of reactivation can be broadly classified into high risk (>10%), moderate risk (1–10%), and low risk (<1%) [1, 2]. HBsAg+ or HBsAg-/anti-HBc+ subjects are at high-risk (>10%) of HBV reactivation if they receive B-cell depleting therapy or undergo hematopoietic stem cell transplantation. Ibrutinib is a Bruton tyrosine kinase (BTK) inhibitor approved for the treatment of various mature B-cell malignancies [3]. Cases of HBV reactivation in hematologic patients receiving ibrutinib therapy have been recently described, both in HBsAg+ and HBsAg-/anti-HBc+ patients [4]. Here we report the first case of HBV reactivation in a seronegative occult hepatitis B patient receiving ibrutinib.

Case presentation

A 61-year-old woman presented in November 2000 with chronic lymphocytic leukaemia (CLL). She was treated with fludarabine, mitoxantrone and dexamethasone, followed by chlorambucil from February 2001 to June 2002.

She remained well until 2021, when she presented with a tonsillar mass that on biopsy showed small lymphocytic lymphoma (SLL). She received the anti-CD20 antibody rituximab, but with the first infusion could only tolerate less than 10% of the intended dose before a serious infusion reaction aborted the treatment. The treatment was then changed to ibrutinib (420 mg/day). Prior to initiation of rituximab, she was negative for HBsAg and anti-HBc. Serum HBV-DNA was not tested.

Investigations / diagnosis / treatment

Four months after ibrutinib treatment, her alanine aminotransferase (ALT) level suddenly increased to 350 U/L. HBsAg became positive, with HBV DNA quantified at 1.92×10^8 IU/ml, confirming HBV-related hepatitis. She had not received any blood product in the prior months, and there was no known HBsAg+ household contacts. Antibodies against hepatitis A, hepatitis C and hepatitis E viruses were negative. Ultrasonography did not show any liver pathology. With no prior clinical or serological evidence of HBV exposure in recent years, a diagnosis of HBV reactivation from seronegative occult hepatitis B infection was made. Entecavir 0.5 mg/day was commenced.

Outcome and follow up

With entecavir treatment, her liver function improved and HBV DNA level declined from 1.92×10^8 IU/ml to 33,900 IU/ml over 4 months. The clinical course was complicated by an intentional overdose of paracetamol (exact dose ingested unknown). ALT rose to 1956 U/L, and aspartate aminotransferase increased to 1324 U/L. There was improvement with N-acetylcysteine. However, her serum HBV DNA was still high at 33,900 IU/ml. Tenofovir alafenamide 25 mg/day was added for better HBV control. At the latest follow-up 6 months after the initial episode of HBV reactivation, she had remained asymptomatic, with ALT at 180 U/L and HBV DNA at 2450 IU/ml (Fig. 1). Her blood values obtained before, during, and after HBV reactivation were shown in Table 1.

Discussion and conclusions

The incidence and severity of HBV reactivation is related to the degree of immunosuppression. Pre-emptive antiviral prophylaxis has been shown to be effective in preventing virologic relapse. Guidelines generally recommend that patient receiving immunosuppressive or cytotoxic therapy should be screened for HBsAg, anti-HBc, and/or HBV DNA [5, 6]. Treatment can be either prophylactic or pre-emptive. Patients with positive serum HBsAg should be treated with antiviral prophylaxis for up to 12–18 months after completion of immunosuppressive therapy [6]. HBV reactivation in patients with prior HBV exposure (HBsAg-/anti-HBc+), however, remains a debatable issue. It is suggested that patients receiving high-risk immunosuppressive regimens are treated similarly to patients with chronic HBV.

Ibrutinib is a relatively new agent targeting BTK in the B-cell signalling pathway. The summary of product characteristics of ibrutinib states that HBV reactivation may occur during treatment and recommends serological testing for HBV and hepatitis C virus prior to treatment [7]. The national Veterans Health Administration [8] identified seven cases of HBV reactivations among 444 at-risk patients, which corresponds to a cumulative incidence of 1.5% in patients with positive anti-HBc irrespective of HBsAg or HBV DNA status; indicating a moderate risk of HBV reactivation [9, 10]. Our case report is consistent with existing literature regarding the risk of HBV reactivation in ibrutinib-treated subjects who were previously HBV-exposed.

It is noteworthy that our patient's hepatitis serology was both anti-HBc and HBsAg negative (although HBV DNA was not checked) prior to initiation of ibrutinib. As IgM anti-HBs antibodies were not measured, acute hepatitis B may not completely be excluded in the present case. Nonetheless, based on detailed clinical history, the fact that she developed HBV reactivation suggests that

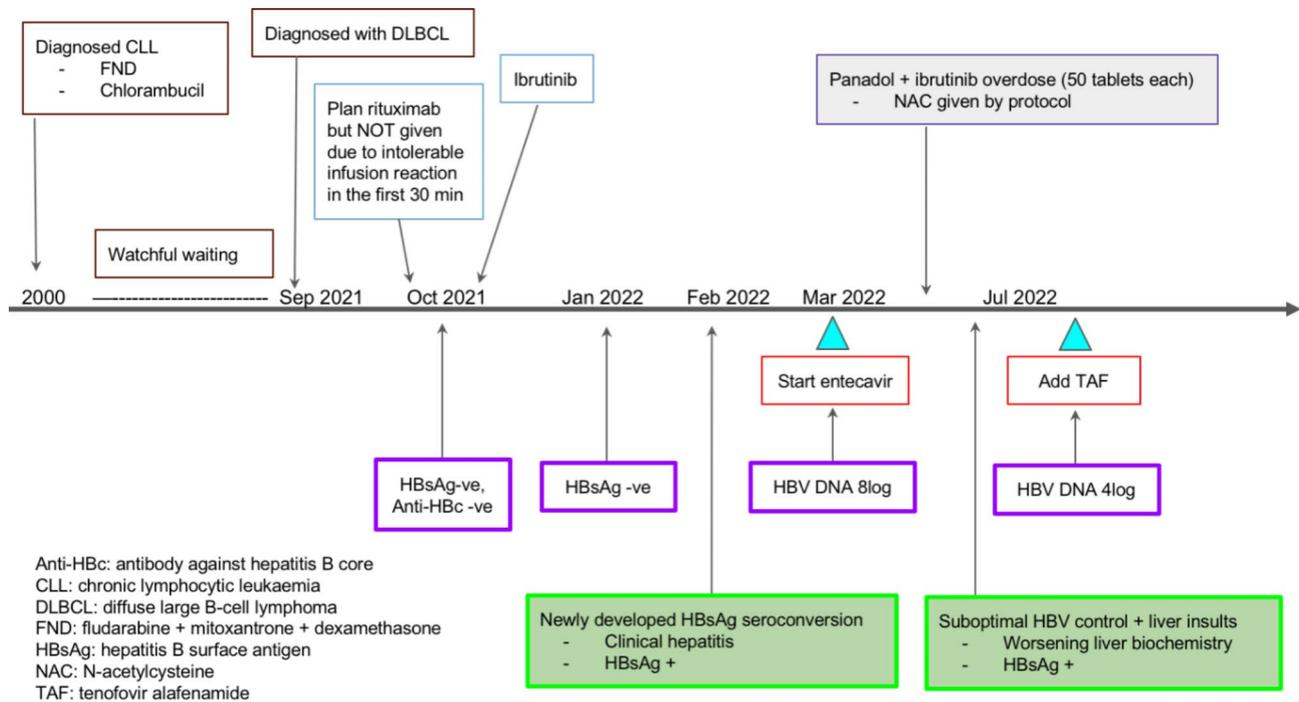

Fig. 1 Summarized course of the haematological disease and HBV reactivation

Table 1 Blood values obtained before, during, and after reactivation

	6/5/2008 (at age 70)	14/10/2021 (before ibrutinib)	15/2/2022 (HBV reactivation)	15/3/2022	6/5/2022	27/7/2022 (paracetamol and ibrutinib overdose)	30/8/2022	13/9/2022
Bilirubin (umol/L)	7	7	12	6	8	30	10	9
ALP (U/L)	48	54	251	61	57	52	81	71
ALT (U/L)	18	12	350	79	141	1956	180	29
AST (U/L)	17	16	202	61	89	1324	203	29
GGT (U/L)	N/A	N/A	N/A	N/A	N/A	58	57	47
HBVDNA	N/A	N/A	N/A	1.92×10^8	6.29×10^5	3.39×10^4	2.45×10^3	N/A
HBsAg	N/A	-ve	+ve	N/A	N/A	+ve	N/A	N/A
Anti-HBc	N/A	-ve	N/A	N/A	N/A	N/A	N/A	N/A
Anti-HBe	N/A	N/A	N/A	N/A	N/A	-ve	N/A	N/A
				Added entecavir		Added tenofovir		

Abbreviations: ALP: Alkaline phosphatase ; ALT: Alanine aminotransferase ; AST: Aspartate aminotransferase ; GGT: Gamma-glutamyl transferase; HBsAg: Hepatitis B surface antigen; HBVDNA: Hepatitis B virus DNA level; anti-HBc: Hepatitis B virus core antibody; anti-HBe: Antibody to hepatitis B e-antigen; N/A: not available.

she was most likely a seronegative occult HBV patient. Anti-HBc antibodies might have waned over time spontaneously and further precipitated by the prior use of fludarabine, which is a well-known lymphodepleting agent [11]. It has been well-recognized that seronegative (i.e., negative for anti-HBc and antibody to HBsAg) occult HBV infection accounts for up to 20% of all occult HBV cases [12, 13].

Our case demonstrates that systematic HBV screening (including HBV DNA) is essential before starting treatment with ibrutinib. In populations with a high incidence of exposure to HBV, it is of paramount importance to

monitor serological and molecular markers of hepatitis B in patients treated by ibrutinib. Moreover, there is a need for more data to confirm the risk of HBV reactivation upon ibrutinib treatment, thereby arriving at an international consensus to support the recommendation of antiviral prophylaxis against HBV reactivation in these patients.

Acknowledgements

None.

Author contributions

LK Lam conceptualized and wrote the article. LY Mak conceptualized and supervised the project. TSY Chan and YY Hwang provided clinical care for the patient and curated data. WK Seto, YL Kwong and MF Yuen critically reviewed the clinical data and manuscript. All authors have approved the final version of this article.

Funding

This research received no external funding.

Data Availability

All relevant data has been described in the case report.

Declarations

Competing interests

LY Mak serves as advisor for Gilead Sciences and Roche Diagnostics. WK Seto received speaker's fees from AstraZeneca and Mylan, is an advisory board member of CSL Behring, is an advisory board member and received speaker's fees from AbbVie, and is an advisory board member, received speaker's fees and researching funding from Gilead Sciences. MF Yuen serves as advisor/consultant for AbbVie, Assembly Biosciences, Aligos Therapeutics, Arbutus Biopharma, Bristol Myer Squibb, Clear B Therapeutics, Dicerna Pharmaceuticals, Finch Therapeutics, GlaxoSmithKline, Gilead Sciences, Immunocore, Janssen, Merck Sharp and Dohme, Hoffmann-La Roche and Springbank Pharmaceuticals, Vir Biotechnology and receives grant/research support from Assembly Biosciences, Aligos Therapeutics, Arrowhead Pharmaceuticals, Bristol Myer Squibb, Fujirebio Incorporation, Gilead Sciences, Immunocore, Merck Sharp and Dohme, Hoffmann-La Roche, Springbank Pharmaceuticals and Sysmex Corporation.

Ethics approval and consent to participate

This study described de-identified clinical data and did not involve extra clinical intervention beyond the standard of care. Ethics approval was not required.

Consent for publication

Written consent for publication was obtained from the patient.

Received: 8 June 2023 / Accepted: 25 July 2023

Published online: 01 August 2023

References

1. Reddy KR, Beavers KL, Hammond SP, et al. American Gastroenterological Association Institute guideline on the prevention and treatment of hepatitis B virus reactivation during immunosuppressive drug therapy. *Gastroenterology*. 2015;148:215–9. quiz e16–7.
2. European Association for the Study of the Liver. Electronic address eee, European Association for the study of the L. EASL 2017 clinical practice guidelines on the management of hepatitis B virus infection. *J Hepatol*. 2017;67:370–98.
3. Davids MS, Brown JR. Ibrutinib: a first in class covalent inhibitor of Bruton's tyrosine kinase. *Future Oncol*. 2014;10:957–67.
4. Iskender G, Iskender D, Ertek M. Hepatitis B Virus Reactivation under Ibrutinib Treatment in a patient with chronic lymphocytic leukemia. *Turk J Haematol*. 2020;37:208–9.
5. Myint A, Tong MJ, Beaven SW. Reactivation of Hepatitis B Virus: a review of clinical guidelines. *Clin Liver Dis (Hoboken)*. 2020;15:162–7.
6. Hwang JP, Lok AS. Management of patients with hepatitis B who require immunosuppressive therapy. *Nat Rev Gastroenterol Hepatol*. 2014;11:209–19.
7. Tjonnfjord SKV, Tjonnfjord EB, Konopski Z, et al. Successful control of Hepatitis B Virus Reactivation following Restart of Ibrutinib in Chronic lymphocytic leukaemia. *Case Rep Hematol*. 2021;2021:1862446.
8. Hunt CM, Beste LA, Lowy E, et al. Veterans health administration hepatitis B testing and treatment with anti-CD20 antibody administration. *World J Gastroenterol*. 2016;22:4732–40.
9. Hammond SP, Chen K, Pandit A, et al. Risk of hepatitis B virus reactivation in patients treated with ibrutinib. *Blood*. 2018;131:1987–9.
10. Innocenti I, Reda G, Visentin A, et al. Risk of hepatitis B virus reactivation in chronic lymphocytic leukemia patients receiving ibrutinib with or without antiviral prophylaxis. A retrospective multicentric GIMEMA study. *Haematologica*. 2022;107:1470–3.
11. Morrison VA. Infectious complications of chronic lymphocytic leukaemia: pathogenesis, spectrum of infection, preventive approaches. *Best Pract Res Clin Haematol*. 2010;23:145–53.
12. Mak LY, Wong DK, Pollicino T, et al. Occult hepatitis B infection and hepatocellular carcinoma: epidemiology, virology, hepatocarcinogenesis and clinical significance. *J Hepatol*. 2020;73:952–64.
13. Raimondo G, Locarnini S, Pollicino T, et al. Update of the statements on biology and clinical impact of occult hepatitis B virus infection. *J Hepatol*. 2019;71:397–408.

Publisher's Note

Springer Nature remains neutral with regard to jurisdictional claims in published maps and institutional affiliations.